## 腰椎右後斜位



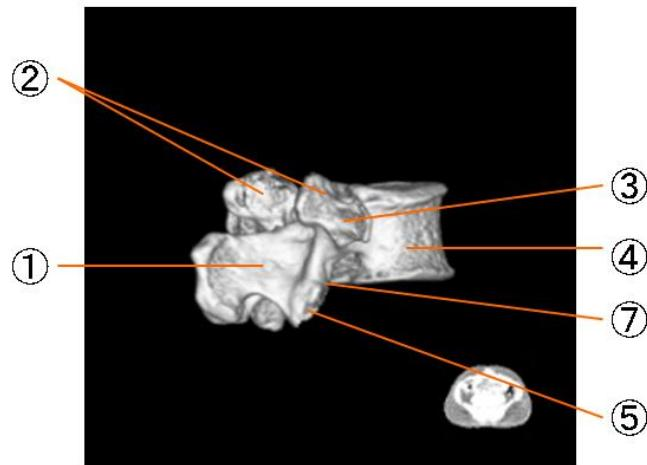

### 腰椎

- |   |       |                            |
|---|-------|----------------------------|
| ① | 棘突起   | spinous process            |
| ② | 上關節突起 | superior articular process |
| ③ | 橫突起   | transverse process         |
| ④ | 椎体    | body of vertebra           |
| ⑤ | 下關節突起 | inferior articular process |
| ⑥ | 上椎切痕  | superior vertebral notch   |
| ⑦ | 下椎切痕  | inferior vertebral notch   |
| ⑧ | 副突起   | Processus accessorius      |
| ⑨ | 乳頭突起  | Processus mamillaris       |
| ⑩ | 椎孔    | Foramen vertebrale         |

## 腰椎右前斜位



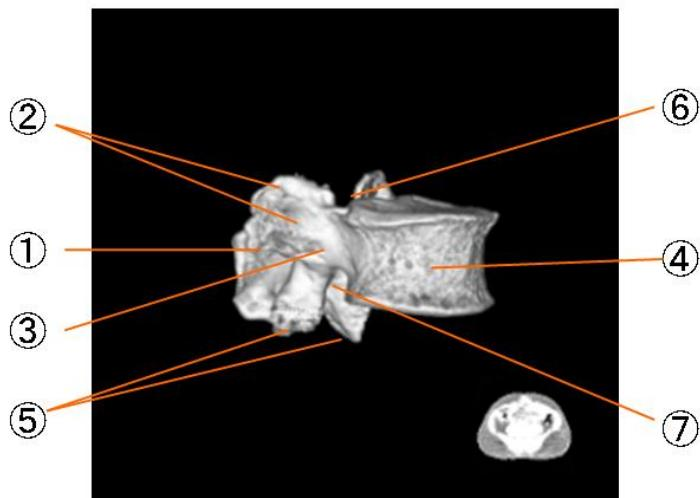

### 腰椎

- |   |       |                            |
|---|-------|----------------------------|
| ① | 棘突起   | spinous process            |
| ② | 上關節突起 | superior articular process |
| ③ | 橫突起   | transverse process         |
| ④ | 椎体    | body of vertebra           |
| ⑤ | 下關節突起 | inferior articular process |
| ⑥ | 上椎切痕  | superior vertebral notch   |
| ⑦ | 下椎切痕  | inferior vertebral notch   |
| ⑧ | 副突起   | Processus accessorius      |
| ⑨ | 乳頭突起  | Processus mamillaris       |
| ⑩ | 椎孔    | Foramen vertebrale         |

## 腰椎右面



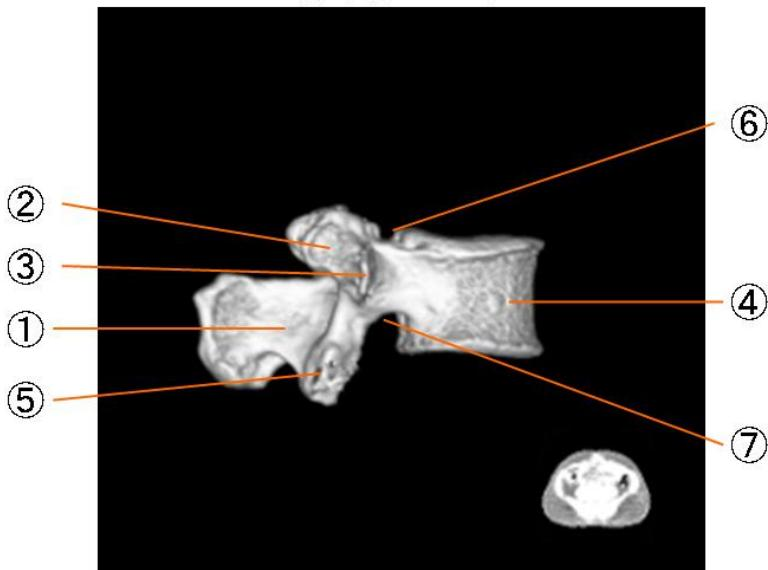

### 腰椎

- |   |       |                            |
|---|-------|----------------------------|
| ① | 棘突起   | spinous process            |
| ② | 上関節突起 | superior articular process |
| ③ | 横突起   | transverse process         |
| ④ | 椎体    | body of vertebra           |
| ⑤ | 下関節突起 | inferior articular process |
| ⑥ | 上椎切痕  | superior vertebral notch   |
| ⑦ | 下椎切痕  | inferior vertebral notch   |
| ⑧ | 副突起   | Processus accessorius      |
| ⑨ | 乳頭突起  | Processus mamillaris       |
| ⑩ | 椎孔    | Foramen vertebrale         |

## 腰椎正面



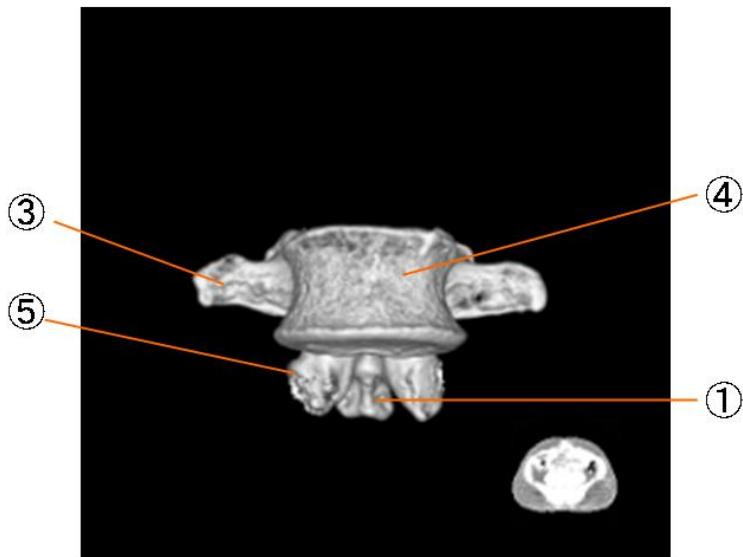

### 腰椎

- |   |       |                            |
|---|-------|----------------------------|
| ① | 棘突起   | spinous process            |
| ② | 上關節突起 | superior articular process |
| ③ | 橫突起   | transverse process         |
| ④ | 椎体    | body of vertebra           |
| ⑤ | 下關節突起 | inferior articular process |
| ⑥ | 上椎切痕  | superior vertebral notch   |
| ⑦ | 下椎切痕  | inferior vertebral notch   |
| ⑧ | 副突起   | Processus accessorius      |
| ⑨ | 乳頭突起  | Processus mamillaris       |
| ⑩ | 椎孔    | Foramen vertebrale         |

## 腰椎左前斜位



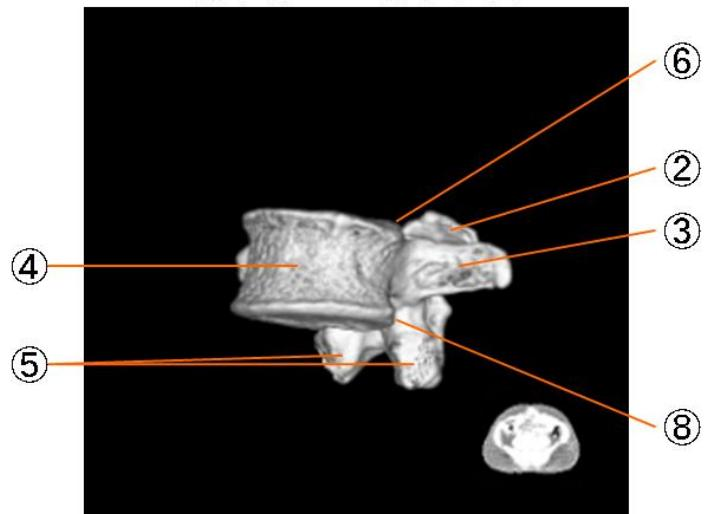

### 腰椎

- |   |       |                            |
|---|-------|----------------------------|
| ① | 棘突起   | spinous process            |
| ② | 上關節突起 | superior articular process |
| ③ | 橫突起   | transverse process         |
| ④ | 椎体    | body of vertebra           |
| ⑤ | 下關節突起 | inferior articular process |
| ⑥ | 上椎切痕  | superior vertebral notch   |
| ⑦ | 下椎切痕  | inferior vertebral notch   |
| ⑧ | 副突起   | Processus accessorius      |
| ⑨ | 乳頭突起  | Processus mamillaris       |
| ⑩ | 椎孔    | Foramen vertebrale         |

## 腰椎左後斜位



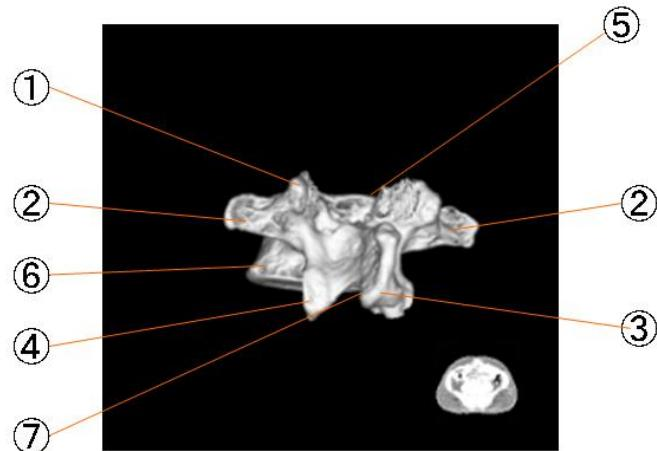

### 腰椎

①	棘突起	spinous process
②	上關節突起	superior articular process
③	橫突起	transverse process
④	椎体	body of vertebra
⑤	下關節突起	inferior articular process
⑥	上椎切痕	superior vertebral notch
⑦	下椎切痕	inferior vertebral notch
⑧	副突起	Processus accessorius
⑨	乳頭突起	Processus mamillaris
⑩	椎孔	Foramen vertebrale

## 腰椎後面



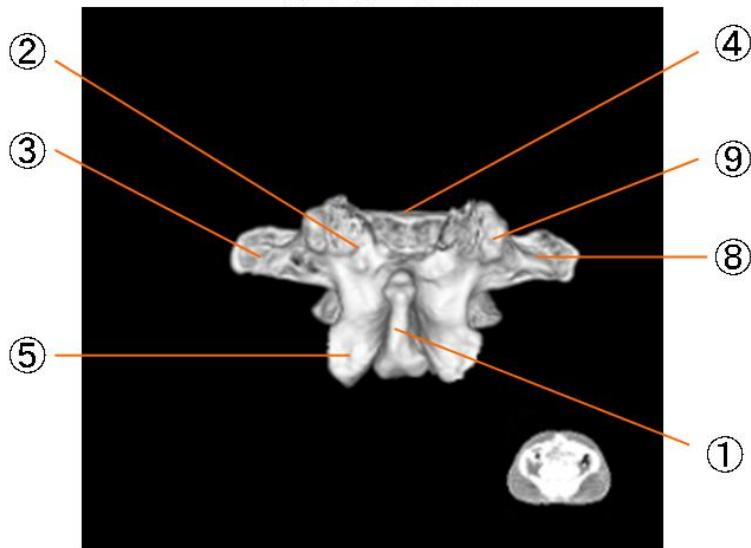

### 腰椎

①	棘突起	spinous process
②	上關節突起	superior articular process
③	橫突起	transverse process
④	椎体	body of vertebra
⑤	下關節突起	inferior articular process
⑥	上椎切痕	superior vertebral notch
⑦	下椎切痕	inferior vertebral notch
⑧	副突起	Processus accessorius
⑨	乳頭突起	Processus mamillaris
⑩	椎孔	Foramen vertebrale

## 腰椎上面



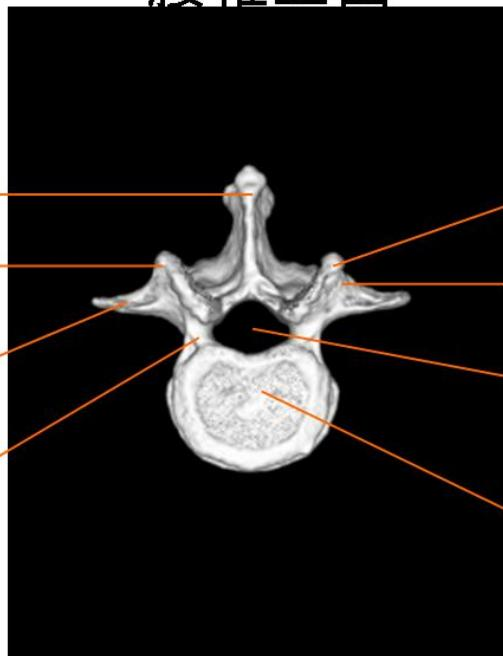

### 腰椎

①	棘突起	spinous process
②	上關節突起	superior articular process
③	橫突起	transverse process
④	椎体	body of vertebra
⑤	下關節突起	inferior articular process
⑥	上椎切痕	superior vertebral notch
⑦	下椎切痕	inferior vertebral notch
⑧	副突起	Processus accessorius
⑨	乳頭突起	Processus mamillaris
⑩	椎孔	Foramen vertebrale